

REVISTA ESPAÑOLA DE ARTROSCOPIA Y CIRUGÍA ARTICULAR



Asociación Española de Artroscopia

Vol. 30. Issue 2. No. 79. September 2023 ISSN: 2386-3129 (printed) 2443-9754 (online)

Monograph: Alternatives in irreparable ruptures of the posterosuperior cuff

Arthroscopic surgical technique for tendon transfer of the lower trapezius

A. Hachem^{1,2}, L. Rojas Ixtacuy^{1,3}

¹ Shoulder Unit. Hospital Universitari de Bellvitge. Barcelona (Spain)

² Shoulder Unit. Centro Médico Teknon. Barcelona (Spain)

³ Instituto Guatemalteco de Seguridad Social. Guatemala

Correspondence:

Dr. Abdul-Ilah Hachem **E-mail:** abelhachem@gmail.com

ABSTRACT

Transfer of the lower trapezius (LT) offers a tool for the management of biologically irreparable posterosuperior rotator cuff ruptures in patients with important biomechanical shoulder demands, since it is a technique in which use is made augmentation with Achilles tendon (AT).

A posterior incision is made over the medial margin of the scapula beneath its spine to locate and dissect the tendon of the LT. The AT allograft is arthroscopically fixed to the greater tubercle by means of a double row "transosseous-equivalent" (TOE) repair procedure using knotless bands, following its passage through a tunnel beneath the fascia of the infraspinatus. Lastly, the tendon is fixed to the tendon of the LT to maximum tension using the Pulvertaft technique and non-resorbable sutures, with the arm in abduction and external rotation. The arm is immobilized in abduction and neutral rotation for 6 weeks to avoid loss of tension in the plasty.

The extensive Achilles tendon contact surface, together with strong fixation in the greater tubercle with the TOE technique, increases the chances for graft integration with the bone. The protection during the postoperative period favors healing of the allograft to the tendon. The result is a dynamic tendinous transfer that restores the biomechanics of the torque in the transverse plane and normal functioning of the glenohumeral joint.

Key words: Shoulder. Rotator cuff. Massive rupture. Tendinous transfer. Lower trapezius.

Received 04 January 2023 Accepted 14 June 2023 Available online: September 2023

ABSTRACT

Técnica quirúrgica artroscópica para transferencia tendinosa del trapecio inferior

La transferencia del trapecio inferior (TI) proporciona una herramienta en el tratamiento de las roturas posterosuperiores del manguito rotador, biológicamente irreparables, en pacientes con elevada demanda biomecánica del hombro, ya que es una técnica en donde se utiliza una aumentación con tendón de Aquiles (TA). Mediante una incisión posterior sobre el borde medial de la escápula e inferior a su espina, se localiza y diseca el tendón del TI. Artroscópicamente se fija el aloinjerto del TA al troquíter mediante una hilera doble "transóseo-equivalente" (TOE) utilizando cintas sin nudos, tras su paso por un túnel debajo de la fascia del infraespinoso. Por último, se realiza la fijación del injerto al tendón del TI a máxima tensión mediante la técnica Pulvertaft utilizando suturas no absorbibles, con el brazo en abducción y rotación externa. Se inmoviliza el brazo en abducción y rotación neutra durante 6 semanas para evitar la pérdida de tensión de la plastia. La amplia superficie de contacto del Aquiles, junto a una fuerte fijación en el troquíter con la técnica TOE, aumenta la posibilidad de la integración del injerto al hueso. La protección durante el postoperatorio favorece la cicatrización del aloinjerto al tendón. El resultado es el de una transferencia tendinosa dinámica que restablece la biomecánica del par de fuerzas en el plano transversal y el normal funcionamiento de la articulación glenohumeral.

Palabras clave: Hombro. Manguito rotador. Rotura masiva. Transferencia tendinosa. Trapecio inferior.



https://doi.org/10.24129/j.reacae.30279.fs2301001

© 2023 Fundación Española de Artroscopia. Published by Imaidea Interactiva in FONDOSCIENCE® (www.fondoscience.com). This is an Open Access article under license CC BY-NC-ND (www.creativecommons.org/licenses/by-nc-nd/4.0/).

Introduction

Irreparable rotator cuff rupture (ICR) is particularly disabling when manifesting in young patients or elderly individuals that still have strong shoulder function demands, representing a genuine challenge for the orthopedic surgeon⁽¹⁻⁴⁾.

Tendon transfer procedures were initially reserved for patients with sequelae following brachial plexus injuries^(3,5,6). This technique was subsequently extrapolated to posterosuperior ICR in the adult, with Gerber being the first to publish satisfactory middle and long term results with transfer of the latissimus dorsi $(LD)^{(7,8)}$. In 2016, Elhassan described the use of the lower trapezius (LT) as another option for posterosuperior ICR, citing multiple advantages versus LD⁽⁶⁾. Finally, the arthroscopically assisted technique was described, effectively eliminating the comorbidities associated with open surgery⁽³⁾.

Preoperative planning. Indications, contraindications, advantages

Before considering tendon transfer, it is important to have exhausted all the conservative management options. The ideal indication of tendon transfer corresponds to an active patient (independently of the biological age), with persistent chronic pain of the shoulder, associated to preserved passive ranges of motion and limitation of active motion, with a positive external rotation lag sign.

The imaging studies should include shoulder radiography in true anteroposterior, axillary and Y scapular projection, together with shoulder magnetic resonance imaging, in search of the following findings:

- 1. Rotator cuff arthropathy corresponding to Hamada 1 or 2, maximum.
- 2. Complete supra- and infraspinatus tendon rupture with fatty degeneration \ge 3, and tendon retraction at glenoid level (Patte \ge 3).

3. Intact subscapularis tendon or with reparable damage.

The patient must show no signs of accessory spinal nerve (ASN) injury and be highly motivated for following and adhering to the postoperative recovery protocol. Lastly, it is very important for the patient to understand the postoperative expectations of a palliative surgical procedure that seeks to improve the pain and range of motion, thereby postponing the need for shoulder arthroplasty.

The contraindications of such transfer are: advanced patient age, Hamada \geq 3 glenohumeral osteoarthrosis, deltoid deficiency, severe chronic deficiency of the subscapularis, or inability to correctly follow the postoperative protocol⁽¹⁾.

Among the advantages of LT with respect to other transfer procedures, mention must be made of its anatomical location of cranial origin, which affords biome-

chanical superiority in that it lies in line with the infraspinatus, resulting in better imitation of the force vector. It also exhibits symmetrical and in phase contraction during abduction and external rotation, which facilitates immediate adaptation and rehabilitation⁽⁹⁾. In turn, the technique complies with all the principles of transfer in that it presents tension and excursion similar to that of the infraspinatus, potentially allowing lesser depression and anterior translation of the humeral head in the context of subscapularis insufficiency⁽⁹⁾.

The present study describes the LT surgical tendon transfer technique, with the following modification: a double row "transosseous-equivalent" (TOE) fixation procedure using knotless bands, similar to fixation of the rotator cuff, which seeks to increase the area of contact, compression and stability of the allograft of the Achilles tendon (AT) to the greater tubercle.

Surgical technique

The surgical technique is shown in Video 1.

Positioning, location and dissection of the tendon of the lower trapezius

Under general anesthesia and brachial plexus block, with a shoulder table, the patient is placed in deck chair position, leaving the entire scapula ipsilateral to the rotator cuff lesion exposed. With patient head immobilization and the extremity to be operated upon in a TRIMANO® positioner (Arthrex), we secure stable and fixed mobility during the different phases of the operation.

The arm is to be fixed in 60-70° flexion, 20° abduction and neutral rotation in order to keep the ASN away from the medial scapular margin during location and dissection of the trapezius tendon. The sterile fields should be adequately placed on the dorsal spine, leaving its lateral zone,

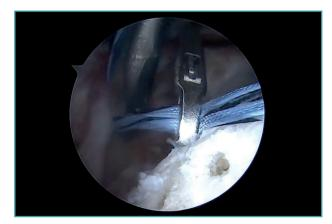

Video 1. Video of the technique.

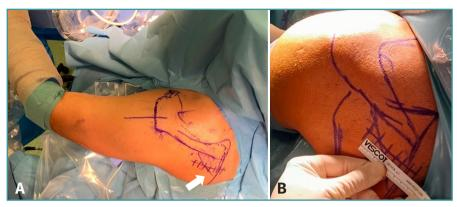

Figure 1. Left shoulder, patient placed in deck chair position, posterior view. A: the sterile fields are placed medial to the dorsal spine, leaving the space between the medial margin of the scapula and the spinous processes free. Using a skin marker, we delimit the acromion, the scapular spine, the medial margin of the scapula and the lateral border of the lower trapezius (arrow), which runs 45° with respect to the medial margin of the scapula; B: we trace the trajectory of a horizontal incision starting 2 cm medial to the medial margin of the scapula and extending 4 cm laterally, parallel to the lower border of the scapular spine.

spine to a maximum of 1-2 cm medial from the medial scapular margin, in order not to damage the ASN that innervates the tendon. Then, dissection is made in the inferior direction, separating the entire tendon of LT from the medial margin of the scapula, thus allowing us to palpate the rhomboid major muscle in a deeper plane. Wide opening of the fascia of the infraspinatus is made to create the entrance to the tunnel where the AT plasty (ATP) will be inserted towards the posterosuperior part of the subacromial space (Figure 2B). The obtained tendon of LT is triangular in shape, with a medial base and lateral vertex that must

i.e., the zone medial to the scapular margin, free. Using a skin marker, we delimit the scapular spine and margins, alongside the line of the lateral margin of LT, which passes about 45° with respect to the scapular spine and medial margin, allowing us to palpate the subtle relief of the tendon of LT with respect to the fascia of the infraspinatus in its fossa (Figure 1).

A horizontal incision is made parallel to the inferior margin of the spine, measuring 6 cm in length and starting 1-2 cm medial to the medial margin of the

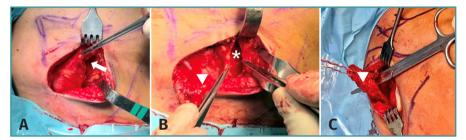

Figure 2. Right shoulder, patient placed in deck chair position, posterior view. A: we identify the axilla of the tendon of the trapezius (arrow), corresponding to the belly of the muscle separated from the fascia of the infraspinatus; B: open fascia of the infraspinatus (star) and its relation to the lower trapezius (LT)(arrowhead); C: LT with anti-tear sutures at its lateral extremity (triangle), with the scissors marking the trajectory of the loop for passing the Achilles graft according to the Pulvertaft technique.

scapula, with prolongation 3-4 cm in the lateral direction. We carefully dissect the subcutaneous tissue towards the adipose tissue covering the fossa of the infraspinatus, lateral to the line traced on the skin of the margin of the tendon of LT, to leave the location of its lateral margin free - this element being surprisingly thin compared with the infraspinatus. This step is crucial during the surgery, since it is here where we locate the so-called "axilla" of the tendon, thus facilitating its identification⁽³⁾ (Figure 2A).

We continue along the trajectory of the tendon to its insertion in the lateral portion of the scapular spine. With a small cotton swab, we carefully dissect the plane separating LT from the fascia of the infraspinatus in the medial direction towards the medial scapular margin. An electroscalpel is used to secure complete deinsertion of the tendon of LT from its broad insertion in the uppermost margin of the be reinforced with anti-tear sutures. Use is made of a less bulky flat suture, SutureTape® 1,3 (Arthrex), to prevent damage during the following traction maneuvers, especially on suturing to AT, which passes through the loop made at the center of the fine medial zone of LT (Figure 2C).

Preparation of the Achilles allograft

This step can be carried out simultaneous to the above procedure, with the assistant surgeons. We prefer an AT allograft without bone block, measuring approximately 15-20 cm in length, as it offers an ample and robust surface for double row compression fixation to the greater tubercle.

Preparation is made with two Krackow sutures using SutureTape® 1.3 mm of a different color. We start from



Figure 3. Achilles tendon allograft prepared with Krackow sutures. Two double SutureTape® (Arthrex) sutures of different colors following entrance and exit, with the same suture color for each of the extremities.

infraspinatus. A long Bengolea forceps loaded with a loop suture is inserted from the PS portal, with exit at the opening of the fascia of the infraspinatus, to exert traction upon the free sutures of AT and transport it from the posterior incision to the subacromial space (Figure 4A). The footprint of the greater tuberosity is routinely prepared with microfractures to facilitate the integration of AT (Figure 4B).

Fixation of the Achilles tendon to the greater tubercle

From the Neviaser portal, the posterior portal or PS, depending on the best angle, we place a 4.75 mm Swive-Lock® (Arthrex) screw preloaded with two double sutures of different color, forming four SutureTape® 1,3 extremities in the posteromedial (PM) zone of the footprint, very close to the humeral joint cartilage. These four extremities are

the narrow end, placing two entrance sutures and two exit sutures at the same end. In this way, we finally obtain four extremities of two sutures and two different colors, which facilitates identification during subacromial insertion to place each suture with the corresponding color on the medial or the lateral side of the greater tubercle (Figure 3).

Arthroscopy: associated lesions, preparation of the greater tubercle and tunnel for passing the Achilles plasty

The following portals are need-

ed for this procedure: standard posterior, acromial lateral, anterolateral (AL) close to the anterior acromial angle, anteromedial (AM) close to the acromioclavicular joint, and posterosuperior (PS) near the posterior acromial angle.

From the standard posterior portal we must carefully explore the joint and rotator cuff, paying special attention to the subscapularis and long portion of the biceps (LPB). Rupture of the former always must be repaired before ATP fixation. If intact, the biceps may be preserved, performing a tenotomy and leaving it free, or knotless tenodesis taking advantage of the loop of the anterolateral implant. These procedures can be carried out with the camera in the standard posterior portal (articular) or in the PS portal (subacromial).

Debridement of the subacromial bursa is carried out, particularly of the posterior portion, to identify the space between the deltoid muscle and the remnant tendon and

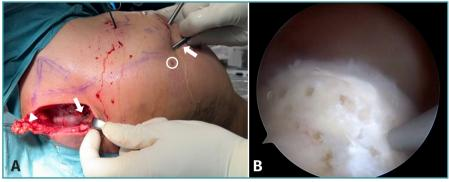

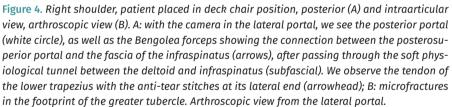

kept away from the footprint in the Neviaser portal in order to prevent them from interfering with the sutures of the ATP during their subacromial insertion.

Then, with the camera in the lateral portal, traction is exerted upon the suture placed with the Bengolea forceps in the PS portal to transport the Achilles sutures. At this point it is crucial to have established (at the start of surgery) the two portals AM and AL with a good angle for placing the anterior screws, so that they can be used to retrieve the suture of the extremity of the AT corresponding to its anteromedial or anterolateral end, preventing any twisting effect. Traction is exerted, displacing the tendon to the anterior portion of the footprint, immediately behind the LPB.

The second SwiveLock[®] screw, loaded with the medial sutures of the AT, is placed through the AM portal in the medial zone of the greater tubercle immediately behind the

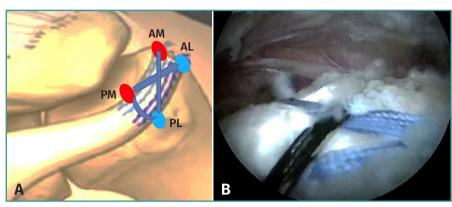

Figure 5. Final fixation of the Achilles tendon graft. A: Schematic representation of the double row transosseous-equivalent (TOE) fixation of the Achilles tendon. The red circles represent the two screws of the medial row and the blue circles those of the lateral row; B: intraarticular view showing two black tapes (SutureTape®) and two blue tapes inter-crossed diagonally, compressing the Achilles to the greater tubercle. Arthroscopic view from the lateral portal. AL: anterolateral; AM: anteromedial; PL: posterolateral; PM: posteromedial.

bicipital groove. This suture is maintained and is not cut at this point. In the same way as before, the third SwiveLock® screw is inserted from the AL portal, loaded with the lateral sutures of the AT together with the two sutures of the same color from one of the sutures of the PM screw that are set

aside in the Neviaser portal. This third screw is placed in the lateral footprint of the greater tubercle posterior to the bicipital groove; the four extremities are cut immediately after fixation. In this way we secure suturing in diagonal by joining both screws, PM and AL. The loop of this third screw can be used, passing the suture from the biceps for fixation, in the event of tenodesis.

Then, the fourth and last SwiveLock® screw is placed through the PL portal loaded with the two remaining ends of the SutureTape[®] of the AM screw and the two remaining unused ends of the SutureTape® set aside in the Neviaser portal corresponding to the PM screw - thus completing the second diagonal suture to configure the transosseous-equivalent (TOE) fixation of the ATP. Finally, great stability with great compression of the AT is achieved (Figure 5). In this surgical phase we free the arm from the TRIMANO® positioner ing fixation with several SutureTape[®] 1.3 mm sutures, passed laterally through the AT and LT (Figures 6A, B and C). The posterior incision and arthroscopic portals are closed and the patient arm is placed in an immobilizer in abduction and external rotation during 6 weeks (Figure 6D).

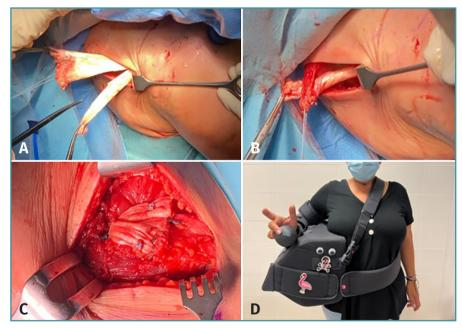

Figure 6. Right shoulder, patient placed in deck chair position, posterior view (A-C) and final view of the patient with postsurgical immobilization (D). A: a horizontal incision of the Achilles tendon graft is made at its free extremity; B-C: the free segments are interlinked one over the other to finally pass them through the loop of the lower trapezius, with fixation using non-resorbable sutures - thus connecting the Achilles tendon to the rest of the lower trapezius (LT) according to the Pulvertaft technique; D: final view of the patient with immobilization to maintain the arm in abduction and external rotation for 6 weeks.

to exert in line traction upon the Achilles from the posterior scapular access, immediately before suturing the plasty to the trapezius, checking that the arm rotates externally.

Fixation of the Achilles tendon to the lower trapezius and final positioning of the extremity

The arm is placed in 40-60° abduction and maximum external rotation. The AT is divided horizontally at its widest end in order to interlink it with the tendon of the LT based on the Pulvertaft fixation technique, ensuring the maximum possible tension dur-

Discussion

Irreparable rotator cuff rupture (ICR) has multiple treatment options such as simple debridement, partial repair with tenotomy / tenodesis of the LPB, superior capsular reconstruction, tendon transfers and reverse arthroplasty, as commented in this monograph. Likewise, there is a risk that improvement might not be lasting⁽⁶⁾; agreement is therefore lacking as to which of the mentioned options is best, and no treatment of choice has been established to date⁽¹⁰⁾. Posterosuperior ICR may present active external rotation loss, especially in the first degrees of abduction, associated to pain⁽¹¹⁾.

The possibility of using tendon transfers for posterosuperior ICR was first described by Gerber in 1988⁽¹²⁾. Since then, tendon transfers have been shown to be effective in improving shoulder pain and mobility⁽¹³⁾. These are joint preservation techniques, and like any transfer process, they require certain criteria to be met in order to secure the expected outcome: excursion and tension similar to those of the muscle being replaced; the tendon traction line must have similar strength and direction; substitution is required of a single function of the muscle being replaced; the transferred muscle must be replaceable; and finally the transferred tendon must substitute at least one degree of strength of the deficient tendon^(3,6,13).

Tendon transfers of the LT using AT cadaver grafts were described by Elhassan in 2016, constituting an alternative to the use of the LD for posterosuperior ICR^(4,9,12). Reddy *et al.* showed that the LT generates a better lever arm in that it is transferred to the footprint of the supra- and infraspinatus, compared with LD. This implies that the LT secures greater recovery of external rotation to 20° abduction of the arm. However, this advantage is eliminated at 90° abduction, where LD affords better external rotation⁽¹⁴⁾. Taking into account that most daily activities requiring external rotation are performed with the arm in the first degrees of abduction, the LT appears to offer an advantage over LD. Omid *et al.* also showed that the LT is better able to recreate the glenohumeral kinematics and reactive forces in the shoulder⁽¹⁵⁾.

One of the main disadvantages of choosing LT for ICR is the need for an allograft, with the possible drawbacks this implies: the need for access to a tissue bank, and increased surgical costs. As an alternative, Valenti has proposed using autologous tendon of the semitendinosus, thereby obviating these purported disadvantages⁽¹⁶⁾. The utilization of fascia of the infraspinatus as an autograft has also been proposed, but has only been studied in anatomical models⁽¹¹⁾.

On considering the factors that can lead to a scantly satisfactory result, it has been seen that in contrast to the LD, subscapularis insufficiency, previous rotator cuff surgery, or the presence of pseudo-paralysis does not exert a significant influence when performing tendon transfer of the LT for posterosuperior ICR⁽⁹⁾. However, the result is much better in patients that maintain active flexion of the shoulder in excess of 60°, with minimum or no shoulder osteoarthrosis, and an interval of at least two years between symptoms onset and surgery⁽⁹⁾. There are situations in which LT transfer in posterosuperior ICR is contraindicated, such as damage to the ASN, cuff arthropathy⁽³⁾, or the presence of local infection⁽³⁾.

In conclusion, LT tendon transfer has been shown to be effective, reproducible and with many advantages with respect to LD transfer, though no long-term results are yet available. The AT fixation technique described in this study is carried out by means of four screws and knotless flat tape cross-interconnected to secure initial strong and stable fixation, with double row TOE compression between the AT and greater tubercle - with persistence of the weak point in healing at the allograft-tendon junction.

Conclusions

- Consensus is lacking regarding the treatment of choice for posterosuperior ICR.
- In this context, LT transfer has been introduced as a new management option with greater anatomical and biomechanical advantages, affording good clinical outcomes over the middle term.
- Tendon transfer procedures constitute palliative surgery. The patient therefore must understand and accept the reasonable expectations of such treatment.
- Adequate patient selection is essential in order to achieve a good result.
- Transfer of the LT requires a graft to reach the greater tubercle, and this constitutes a limitation of the technique.
- The use of an Achilles tendon allograft fixed with four implants and interconnected tape in double row configuration appears to increase compression and stability of the greater tubercle.

Supplementary material

The video of the technique accompanying this article can be seen at:

https://fondoscience.s3.eu-west-1.amazonaws.com/ fs-reaca-videos/reaca.fs2301001-transferencia-tendinosatrapecio-inferior.mp4

Ethical responsibilities

Conflicts of interest. The authors state that they have no conflicts of interest.

Financial support. This study has received no financial support.

Protection of people and animals. The authors declare that this research has not involved human or animal experimentation.

Data confidentiality. The authors declare that the protocols of their work centre referred to the publication of patient information have been followed.

Right to privacy and informed consent. The authors declare that no patient data appear in this article.

References

- 1. Wagner ER, Woodmass JM, Welp KM, et al. Novel arthroscopic tendon transfers for posterosuperior rotator cuff tears latissimus dorsi and lower trapezius transfers. JBJS Essent Surg Tech. 2018 Apr 25;8(2):e12.
- Ghoraishian M, Stone MA, Elhassan B, Abboud J, Namdari S. Techniques for lower trapezius tendon transfer for the management of irreparable posterosuperior rotator cuff tears. J Orthop. 2020 Aug 15;22:331-5.
- Wagner ER, Elhassan BT. Surgical Management of Massive Irreparable Posterosuperior Rotator Cuff Tears: Arthroscopic-Assisted Lower Trapezius Transfer. Curr Rev Musculoskelet Med. 2020 Oct;13(5):592-604.
- Clouette J, Leroux T, Shanmugaraj A, et al. The lower trapezius transfer: a systematic review of biomechanical data, techniques, and clinical outcomes. J Shoulder Elbow Surg. 2020 Jul;29(7):1505-12.
- Crepaldi BE, Neto JQL, Rezende MR, Júnior RM, Scarcella DS. Lower Trapezius Transfer for Patients With Brachial Plexus Injury. Hand (N Y). 2019 Mar;14(2):179-86.
- 6. Elhassan BT, Wagner ER, Werthel JD. Outcome of lower trapezius transfer to reconstruct massive irreparable poste-

rior-superior rotator cuff tear. J Shoulder Elbow Surg. 2016 Aug;25(8):1346-53.

- Gerber C, Vinh TS, Hertel R, Hess CW. Latissimus dorsi transfer for the treatment of massive tears of the rotator cuff. A preliminary report. Clin Orthop Relat Res. 1988 Jul;(232):51-61.
- 8. Gerber C. Latissimus dorsi transfer for the treatment of irreparable tears of the rotator cuff. Clin Orthop Relat Res. 1992 Feb;(275):152-60.
- Elhassan BT, Sánchez-Sotelo J, Wagner ER. Outcome of arthroscopically assisted lower trapezius transfer to reconstruct massive irreparable posterior-superior rotator cuff tears. J Shoulder Elbow Surg. 2020 Oct;29(10):2135-42.
- 10. Srinivasan RC, Elhassan BT, Wright TW. Rotator Cuff Repair and Reconstruction. J Hand Surg Am. 2021 Jun;46(6):493-500.
- Moraiti K, Zampeli F, Reinares F, Gantsos A, Valenti P. Feasibility of lower trapezius transfer extended by the infraspinatus fascia for restoration of external rotation in irreparable posterosuperior rotator cuff tears: an anatomical study. Eur J Orthop Surg Traumatol. 2021 May;31(4):661-7.
- Ek ET, Lording T, McBride AP. Arthroscopic-Assisted Lower Trapezius Tendon Transfer for Massive Irreparable Posterosuperior Rotator Cuff Tears Using an Achilles Tendon-Bone Allograft. Arthrosc Tech. 2020 Nov 20;9(11):e1759-e1766.
- Li X, Galvin JW, Zalneraitis BH, et al. Muscle Tendon Transfers Around the Shoulder: Diagnosis, Treatment, Surgical Techniques, and Outcomes. J Bone Joint Surg Am. 2022 May 4;104(9):833-50.
- Reddy A, Gulotta LV, Chen X, et al. Biomechanics of lower trapezius and latissimus dorsi transfers in rotator cuff-deficient shoulders. J Shoulder Elbow Surg. 2019 Jul;28(7):1257-64.
- Aibinder WR, Elhassan BT. Lower trapezius transfer with Achilles tendon augmentation: indication and clinical results. Obere Extrem. 2018;13(4):269-72.
- Valenti P, Werthel JD. Lower trapezius transfer with semitendinosus tendon augmentation: Indication, technique, results. Obere Extrem. 2018;13(4):261-8.