



Cover image

Full thickness chondral ulcers of the patella and femoral condyle of the knee

Úlceras condrales de espesor completo en rótula y cóndilo femoral de rodilla

I. Guillén Vicente

Cartilage Unit. Clínica CEMTRO. Madrid (Spain)

Correspondence:

Dra. Isabel Guillén Vicente

E-mail: isabel.guillen@clinicacentro.com

Received 13 January 2021

Accepted 14 de January 2021

Available online: January de 2021

Full thickness chondral ulcers of the patella and femoral condyle of the knee. The lesions are seen following a medial para-patellar approach on the right knee. The

lesions have been debrided and prepared for autologous chondrocyte grafting.



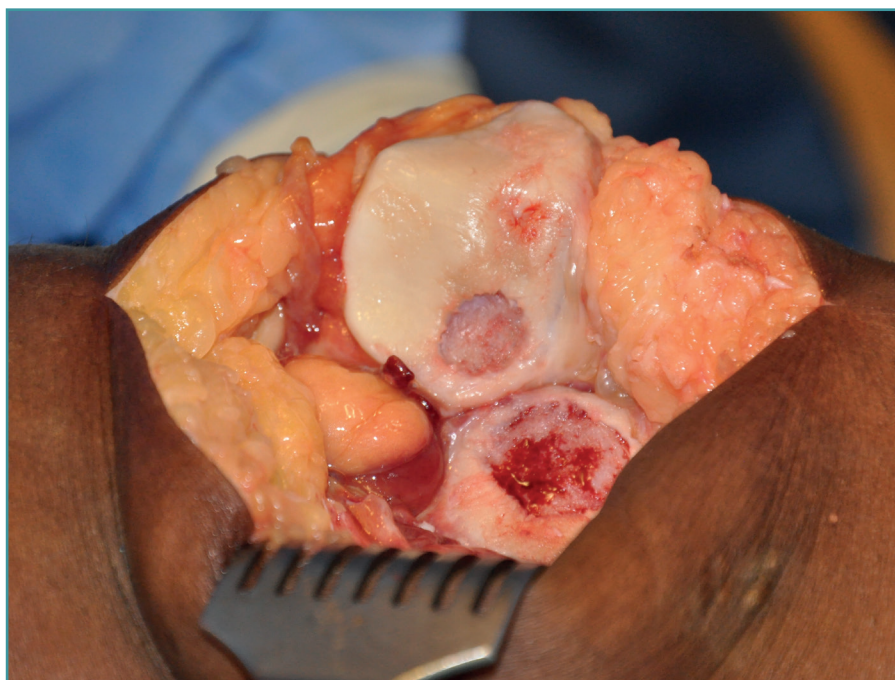

<https://doi.org/10.24129/j.reaca.28171.fs2012053en>

© 2021 Fundación Española de Artroscopia. Published by Imaidea Interactiva in FONDOSCIENCE® (www.fondoscience.com). This is an Open Access article under license CC BY-NC-ND (www.creativecommons.org/licenses/by-nc-nd/4.0/).